Key diagram

06.001

ARTERIES - WHITE

VEINS - BLACK



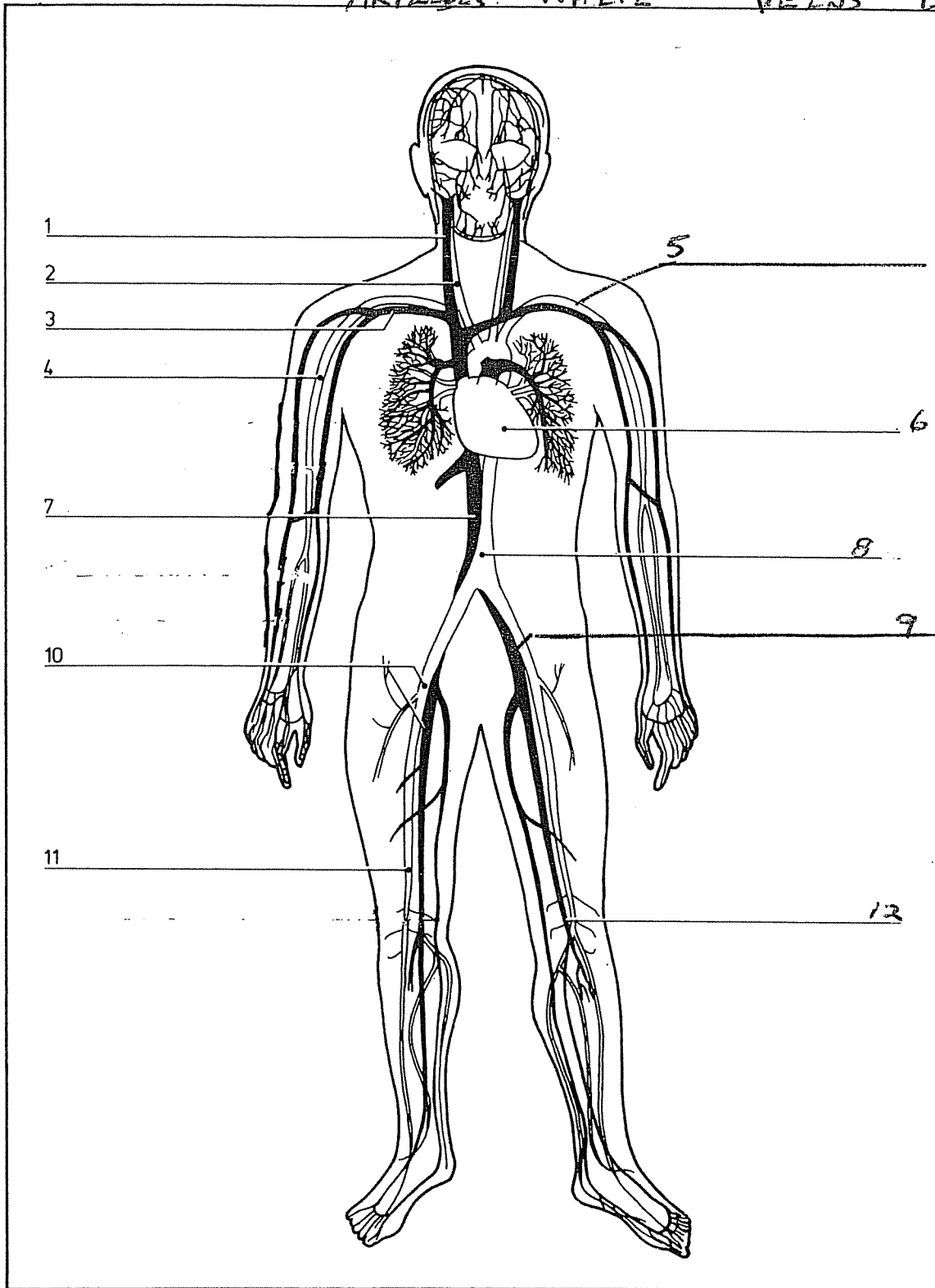

Anterior view showing major arteries (white) and veins (black)

- jugular vein
- Common carotid artery
- Subclavian vein
- Brachial artery
- SUBCLAVIAN ARTERY**

- Inferior vena cava
- ABDOMINAL AORTA.**
- Common iliac artery
- ILIAC vein**
- Femoral artery
- Heart
- Aorta
- Femoral vein

